Ameloblastic Fibro-odontoma

Jay Hansel Tabije,1 Leila Salera,2 Jose Angelo Militante1

¹Oral and Maxillofacial Surgery and Implantology, St Jude Hospital and Medical Center, Philippines ²College of Dentistry, University of the East Manila, Philippines

Key words: ameloblastic, fibroma, odontoma

ISSN 2507-8364 (Online) Printed in the Philippines. Copyright© 2018 by the PJP. Received: 23 September 2018. Accepted: 5 October, 2018. Published online first: 12 October 2018. https://doi.org/10.21141/PJP.2018.013

Corresponding author: Leila T. Salera, RN, MD, FPSP E-mail: docleisalera@gmail.com

INTRODUCTION

A seven-year-old male was referred for consult at the oral & maxillofacial surgery & implantology section of the hospital due to a large asymptomatic left maxillary mass resulting to a noticeable facial asymmetry. Clinical examination showed a solitary bony hard swelling on the left posterior maxilla exhibiting buccal and palatal expansion. Tooth mobility of the left premolars and absent permanent molar are likewise noted (Figure 1). CT scan showed an enlarging mass on the left posterior maxilla exhibiting an amorphous ovoid opacity surrounded by a defined radiolucent border overlying the crown of a permanent molar displacing the maxillary

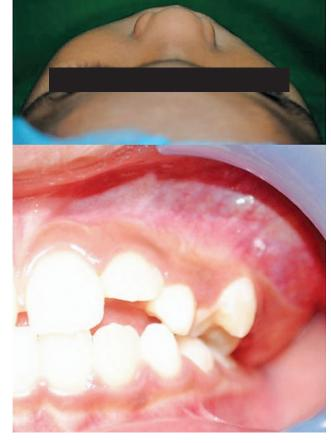

Figure 1. Clinical appearance. Mass producing facial asymmetry on left side of the patient, intra oral finding showing an evident bony hard mass on the posterior region of the left maxilla with noticeable altered eruption pattern of the left permanent molars.





Tabije et al, Ameloblastic Fibro-odontoma

sinus floor without perforating it. (Figure 2) Based on the initial diagnostics considered impressions where ameloblastic fibro-odontoma and calcifying epithelial odontogenic tumor. Patient was admitted, prepared, once cleared underwent surgical enucleation of the mass under GETA via an intra-oral Lefort 1 incision, the mass was then submitted for histopathologic examination. 11 months after the operation (Figure 3), both clinical and radiographic findings show no sign of recurrence.

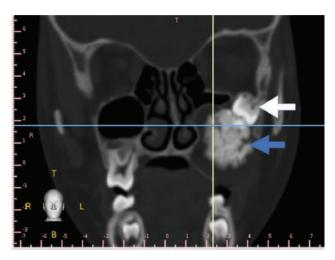

Figure 2. Coronal cut CT scan showing impacted permanent molar and large amorphous opacity surrounded by a defined radiolucency.

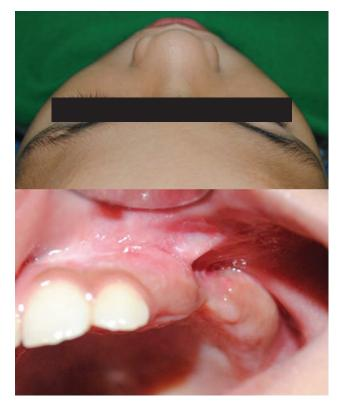

Figure 3. Clinical appearance 11 months post-operatively showing improvement in facial symmetry and defect on the operative site with no clinical sign of recurrence.

Histologic examination revealed a benign tumor composed of ameloblastic islands amidst a cellular fibrous background (Figure 4), and areas showing dentin formation. (Figure 5). Histomorphologic features were consistent with an ameloblastic fibro-odontoma.

As listed in the updated 2017 WHO classification of benign odontogenic tumors and cyst, a handful are considered calcifying types of epithelial or mixed lesions.¹ In a review by Augello et.al. regarding AFO the prevalence is set at 1-3.4% among odontogenic tumors with no gender predilection equally found on either jaw but is seen more occurring in the molar regions also associated with an impacted tooth.² Generally seen with a mean age of 11.5 years which together with the complaint of an asymptomatic growing mass together with the distinct calcification on diagnostic imaging can be considered an important criterion for considering AFO.² AFO is currently recognized as part of the histologic spectrum of developing odontomas, although it is argued that in some cases of AFO neoplastic changes may be possible specially with large AFO.³

AFO has histologic features identical to ameloblastic fibroma (AF) with a hard tissue component consisting of dental hard structures.¹ The AF component is the "soft tissue" component", while the "hard tissue" component contains a calcifying component composed of enamel and dentin structures.^{1,4} AFO is described in its WHO (World Health Organization) classification as a lesion similar to AF, and both have been defined as hamartomatous lesions, believed to be stages of odontoma formation.^{2,5} Similar to what most authors suggest this case of a large AFO was primarily managed conservatively with enucleation, reserving more ablative surgery for rare cases of recurring AFO as well as confirmed malignant transformations.

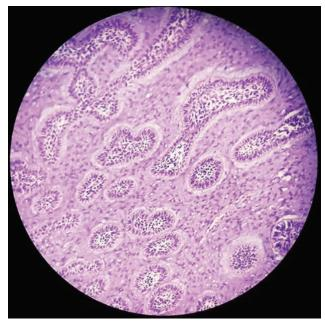

Figure 4. Ameloblastic islands in a fibromyxoid background (H & E, 40x).

Philippine Journal of Pathology | 31

Tabije et al, Ameloblastic Fibro-odontoma

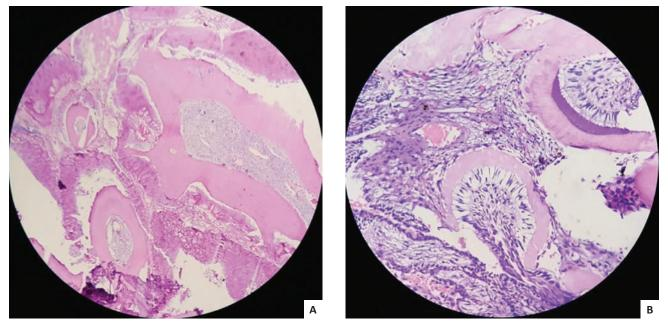

Figure 5. Areas with dentin formation (H & E, [A], 40x and [B], 100x).

ETHICAL CONSIDERATION

Patient consent was obtained before submission of the manuscript.

STATEMENT OF AUTHORSHIP

All authors certified fulfillment of ICMJE authorship criteria.

AUTHOR DISCLOSURE

The authors declared no conflict of interest.

FUNDING SOURCE

None.

REFERENCES

- 1. Barnes L, Eveson, JW, Reichart P, Sidransky, D, eds. WHO Classification of Tumours, Pathology and Genetics of Head and Neck Tumours. Lyon, France, 2005.
- Augello M, Rabufetti A, Ghazal G, Yurtsever H, Leiggener C. Ameloblastic fibro-odontoma in children. Clinical aspects and review of literature. Oral and Maxillofacial Surgery Cases. 2017;3(2):34-41. https://doi.org/10.1016/j.omsc.2017.01.001.
- Wright JM, Vered M. Update from the 4th edition of the World Health Organization classification of head and neck tumours: Odontogenic and maxillofacial bone tumors. Head Neck Pathol. 2017;11(1):68-77. PMID: 28247226. PMCID: PMC5340735. https://doi. org/10.1007/s12105-017-0794-1.
- 4. Martinez A. Mandible/maxilla benign tumors/ tumor-like conditions odontoma. Retrieved from http://www.pathologyoutlines.com/topic/mandible maxillaodontoma.html.
- Kumar LKS, Manuel S, Khalam SA, Venugopal K, Sivakumar TT, Isaac J. Ameloblastic fibro-odontoma. Int J Surg Case Rep. 2014;5(12):1142-4. PMID: 25437658. PMCID: PMC4276268. https://doi. org/10.1016/j.ijscr.2014.11.025.

Disclaimer: This journal is **OPEN ACCESS**, providing immediate access to its content on the principle that making research freely available to the public supports a greater global exchange of knowledge. As a requirement for submission to the PJP, all authors have accomplished an **AUTHOR FORM**, which declares that the ICMJE criteria for authorship have been met by each author listed, that the article represents original material, has not been published, accepted for publication in other journals, or concurrently submitted to other journals, and that all funding and conflicts of interest have been declared. Consent forms have been secured for the publication of information about patients or cases; otherwise, authors have declared that all means have been exhausted for securing consent.